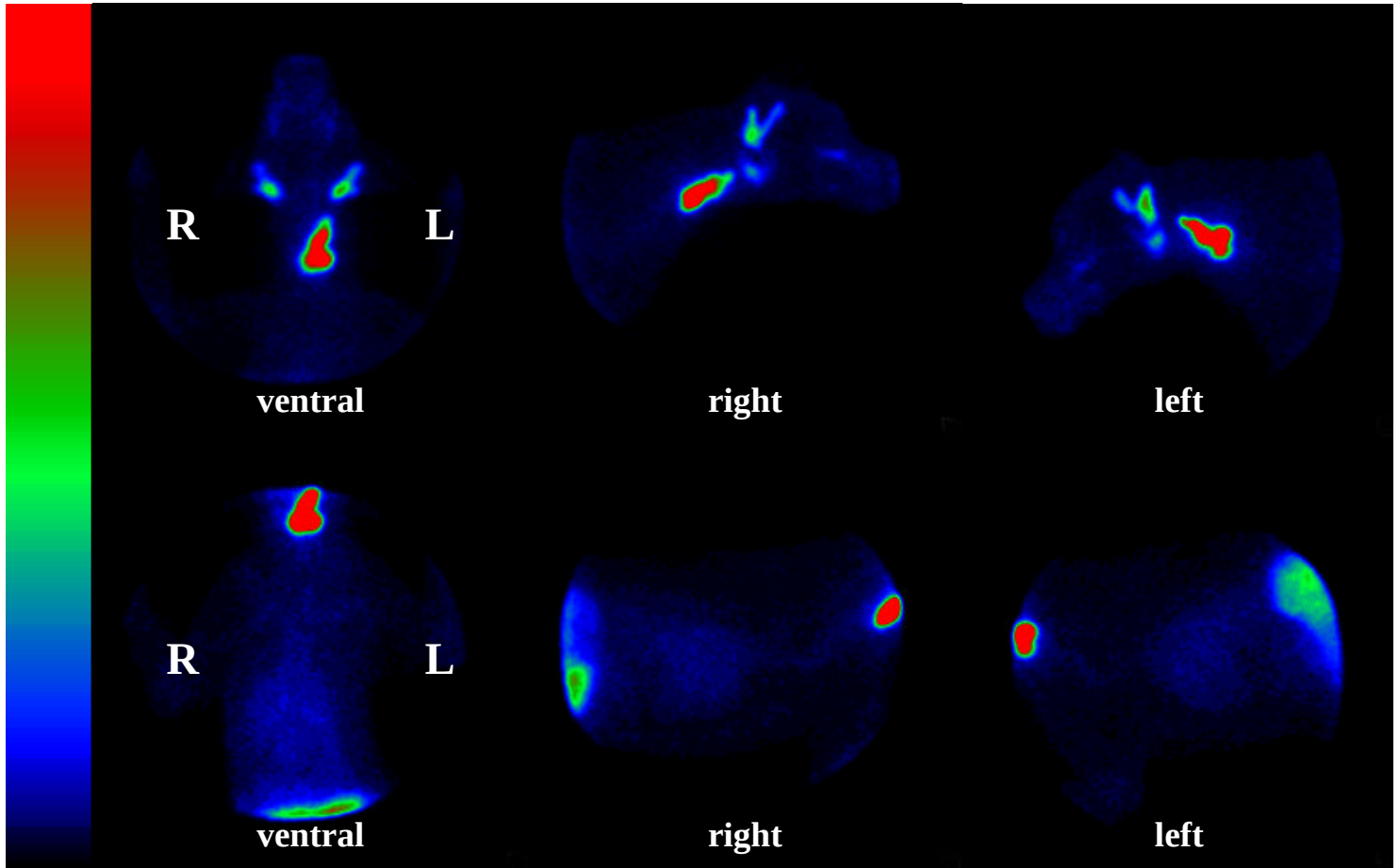




Planar Thyroid Scintigraphy

Species: Canine

Breed: Golden Retriever

Age: 13 years

Sex: female

Isotope: ^{99m}Tc

Chemical Form: Pertechnetate

Interpretation: This pattern is most consistent with a left sided, functional thyroid carcinoma causing hyperthyroidism (and suppression of the right thyroid lobe)